FEATURES OF BASAL CELL CANCER:

- 1) Arborizing Vessels
- 2) Fine Short Telangiectasia
- 3) Blue/Grey Globules (Non-Aggregated)
- 4) Blue/Grey Ovoid Nests
- 5) Shiny White Structures
- 6) Ulcerations/Erosions
- 7) Leaf Like Structures
- 8) Brown Dots











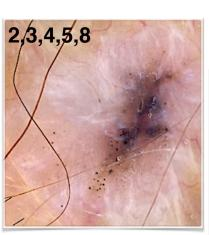

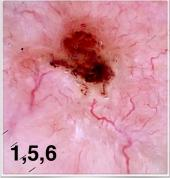

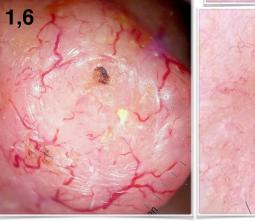

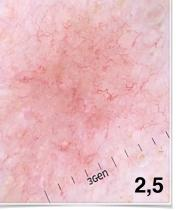

BASAL CELL CARCINOMA

October 2018. Issue 1.

Dr. E. Sawvers. MD, CCFP, FCFP.



