

**the
network**

SCOPE IT OUT

Dermoscopy Bulletin for Family Physicians

DERMOSCPIC FEATURES

Actinic Keratosis, Keratoacanthoma, SCC-IS, SCC



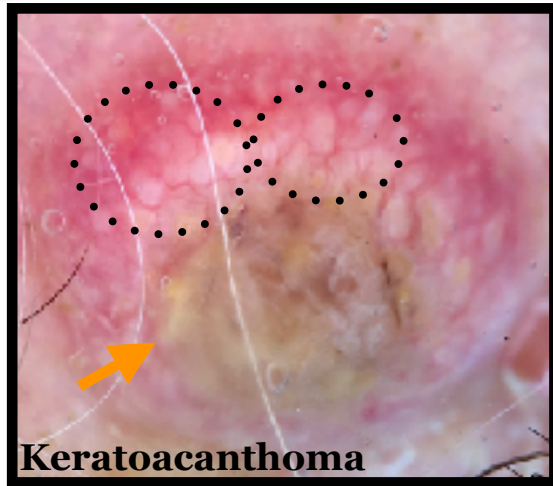

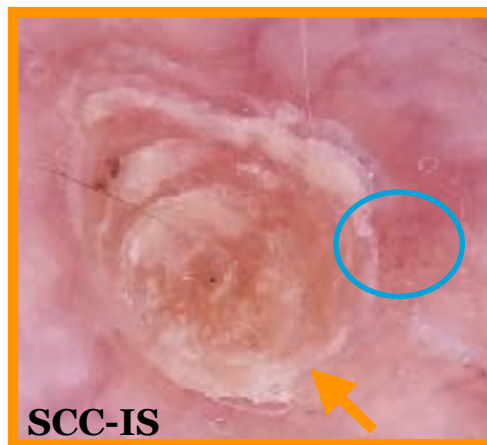

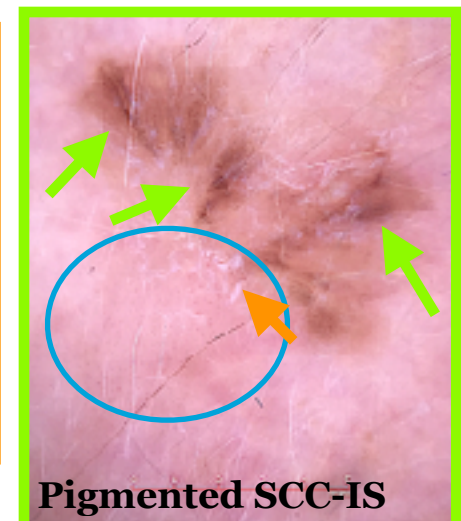

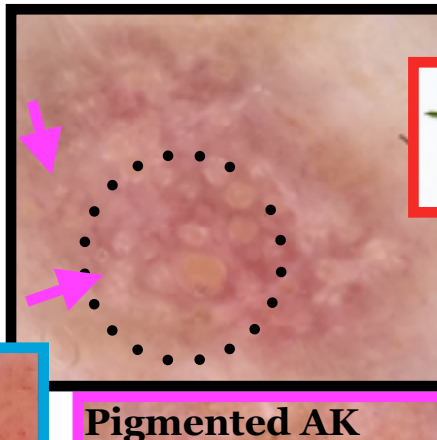

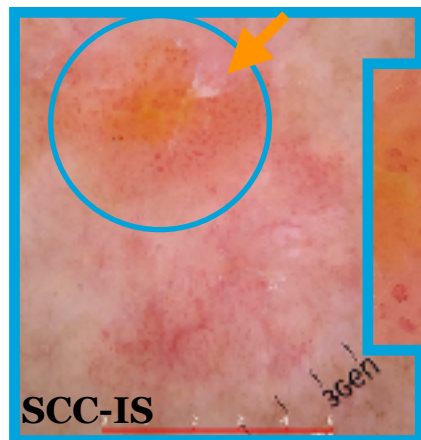

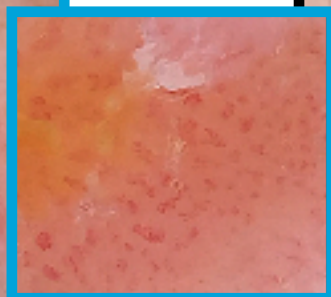

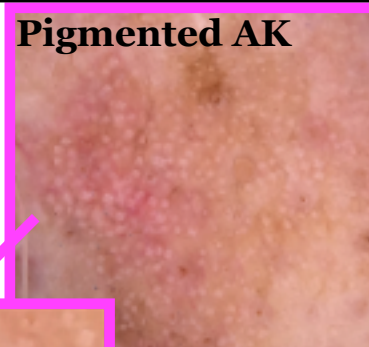

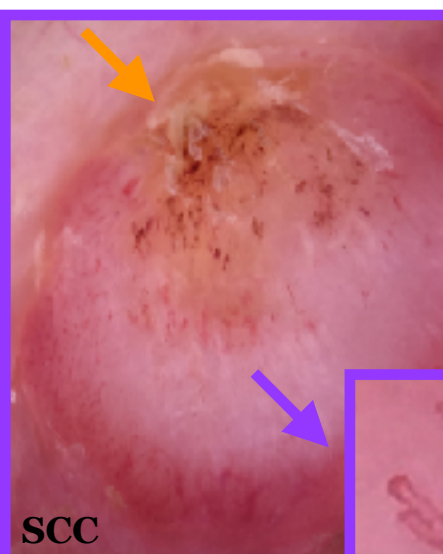

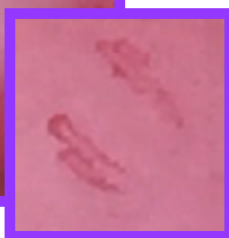

Glomerular vessels (focal clusters)

Hairpin vessels (within white halo)

White Circles

Strawberry Pattern (facial)

Brown Circles

Brown Dots (Radial)

Rosettes

Yellow Scale